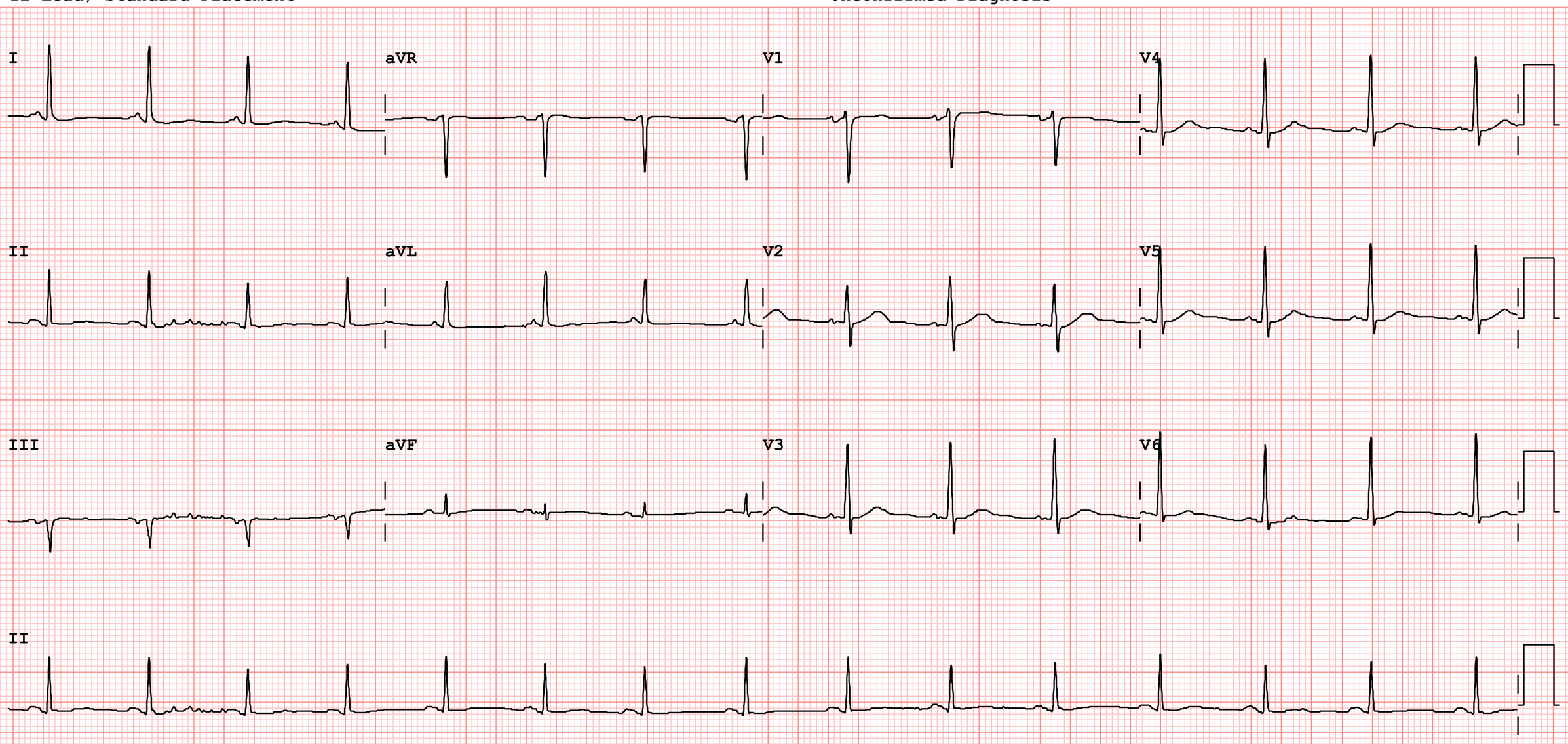
PALOD SHYAMSUNDAR 31/01/2024 13:48:49

68 Years Male SRINIVASA HEART CENTRE,HNK,WGL.

Rate	89	. SINUS RHYTHM	normal P axis, V-rate 50- 99
RR	674	. ABNORMAL R-WAVE PROGRESSION, EARLY TRANSITION	QRS area>0 in V2
PR	121		
QRSD	62		
QT	324		
QTcB	395		
QTcF	370		
--AXIS--			
P	12		
QRS	7		
T	53		

- OTHERWISE NORMAL ECG -

12 Lead; Standard Placement Unconfirmed Diagnosis



Device: Speed: 25 mm/sec Limb: 10 mm/mV Chest: 10.0 mm/mV F 60~ 0.15-150 Hz 100B CL P?